#### 6(2) 60-70

# **Research Article**

# The effect of different concentrations of *Lacticaseibacillus casei* on the growth performance and intestinal morphology of zebrafish (*Danio rerio*)

# S. S. Alavinezhad<sup>1</sup>, R. Kazempoor<sup>2\*</sup>, S. Kakoolaki<sup>3\*</sup>, S. A. A. Anvar<sup>4</sup>

<sup>1</sup>Department of Aquatic Animal Health, Faculty of Veterinary Medicine, University of Tehran, Tehran, Iran <sup>2</sup>Department of Biology, Roudehen Branch, Islamic Azad University, Roudehen, Iran

<sup>3</sup>Iranian Fisheries Sciences Research Institute, Agricultural Research, Education and Extension Organization, Tehran, Iran <sup>4</sup>Department of Food Hygiene, Science and Research Branch, Islamic Azad University, Tehran, Iran

Received: September 2020

Accepted: November 2020

#### Abstract

Considering the increasing rate of antibiotic resistance and consequently the need for using alternative compounds to increase immunity and prevent diseases, the present study aimed to investigate the effects of Lacticaseibacillus casei on the growth indices and intestinal morphology of adult zebrafish. This study was conducted on 80 zebrafish (mean weight: 0.25±0.05 g and mean length:  $2.5\pm0.05$  cm), which were assigned to four groups with two replications. Three of the groups received L. casei at each of the concentrations of  $1.5 \times 10^4$ ,  $1.5 \times 10^7$ ,  $1.5 \times 10^8$  CFU/ml, and one served as the control, which was fed with the basic diet. Samples were collected to examine the weight (W), length (TL), condition factor (CF), and intestinal morphological changes of the fish at the end of the study. The results showed that the probiotic diet boosted the weight and length of the fish compared to the control group (p > 0.05).

\*Equally Correspondence: R Kazempoor, Department of Biology, Roudehen Branch, Islamic Azad University, Roudehen, Iran (e-mail: r.kazempoor@riau.ac.ir), S Kakoolaki, Iranian Fisheries Sciences Research Institute, Agricultural Research, Education and Extension Organization, Tehran, Iran (e-mail: bsh443@gmail.com). Based on these results, feeding with L. casei probiotic exerted the most potent and least impact on the growth of the fish at the concentrations of  $1.5 \times 10^8$  CFU/ml and  $1.5 \times 10^7$  CFU/ml, respectively. There was also a significant change in intestinal villous length after receiving the probiotic diet compared with the control group (p < 0.05). However, intestinal villous length was not significantly different comparing the groups receiving different concentrations of the probiotic (p>0.05). Based on the results of this study and observed increased length of intestinal villous after being fed with L. casei, which will subsequently increase the nutrient absorption and growth of fish, it is recommended to use this probiotic at the indicated concentrations (1.5×10<sup>8</sup> CFU/ml) as a dietary supplement.

**Keywords**: *Lacticaseibacillus casei*, Growth performance, Intestinal morphology, *Danio rerio* 

# Introduction

Probiotics are living microbial cells used as dietary supplements to improve the host's health (Nguyen et al, 2017). In recent years, the use of probiotics in aquaculture has expanded significantly. The importance of using probiotics in aquaculture lies within the ability of these bacteria in colonizing in the gastrointestinal tract, improving the host's health in various ways such as preventing the entry of pathogens, increasing survival, and enhancing the immune response. (Lazado et al., 2011; González-Félix et al., 2018). In addition, these bacteria have been noted to affect the morphology of the intestine (e.g., increasing the length of villous, increasing the number of intestinal folds, enhancing nutrient uptake, and facilitating digestion) (Jang et al., 2019; Yang et al., 2019; Najafabad et. al., 2016). Due to the increased prevalence of therapy-resistant pathogenic bacteria and because of the accumulation of antibiotics in the tissues of living organisms, the use of antibiotics to treat bacterial infections in aquaculture has decreased in recent years; therefore, using alternative methods and agents, such as probiotic bacteria, seems to be inevitable (Peredo et al., 2015).

Among valuable probiotics are the bacteria belonging to the Lactobacillus (LAB) family, covering a number of most important probiotic microorganisms, which was first studied in 1780 (Aryana and Olson, 2017). Most probiotic microorganisms are lactic acid bacteria, which are Gram-positive cocci (sphere-shaped) or bacilli (rod-shaped) and do not produce spores. Lactic acid is the main and characteristic compound produced by these bacteria (Bhavani and Sundar, 2014). In recent decades, Lactobacillus has been used as a valuable species in the aquaculture industry (Kuebutornye *et al.*, 2020). Lactobacillus can increase the host's growth and resistance against pathogens by boosting the intestinal structure and microbial flora (Dawood *et al.*, 2016; Mirabdollah Elahi *et al.*, 2020).

*Lacticaseibacillus casei*, formerly known as *Lactobacillus casei*, is a member of the Lactobacillus family, which was introduced by the QPS report in 2016 as a safe microorganism for being used in foods, and its positive effects on intestinal structure have been shown in various studies (EFSA, 2016; Xu *et al.*, 2020).

Zebrafish (Danio rerio) is one of the freshwater fish belonging to the Cyprinidae family, which in recent years has been used in many studies as a valuable model for investigating the developmental stages and diseases of vertebrates. This fish has several advantages such as evolutionary genes, small size, which allows keeping a large number of fish in a relatively small space, having external fertilization, transparent embryos (which make it possible to directly study the evolutionary process), the ease of use of water-soluble drugs and chemicals, and finally their applicability in studying mutations (Keller and Keller, 2018). According to the above-mentioned and the effects of probiotic bacteria on the growth

and structure of fish intestine, this study was performed to investigate the effects of feeding with *L. casei* probiotic on the functional growth and morphology of zebrafish intestine.

# Materials and methods

Experimental fish and husbandry conditions In this experiment, 80 pieces of male and female zebrafish (average weight:  $0.25 \pm 0.05$ g and average length:  $2.5 \pm 0.05$  cm) were purchased from an ornamental fish breeding center in Shahriar, Tehran (Iran). For adaptation, the fish were transferred and maintained in the research complex of the Islamic Azad University, Science and Research Branch, Shahriar, Tehran, for two weeks before the study. During the study, the condition of maintaining the fish was 26  $\pm$  $0.05^{\circ}$  C, pH = 7-7.5, and dark/light cycle of 12:12 hours. The fish were fed based on 2% of body weight, twice a day. On a daily basis, 30% of the water of aquariums was removed and replaced with chlorine-free water.

#### Bacterial strains and culture condition

Lactobacillus casei ATCC 393 was obtained from the Microbial Bank of Iranian Biological Resource Center. To prepare the required logarithm, an initial lyophilized suspension of the bacterium was poured into a test tube containing MRS broth (Merck, Germany) and incubated under aerobic condition for 24-48 hours at 35° C and 150 rpm. Then the desired growth turbidites  $(1.5 \times 10^4, 1.5 \times 10^7, \text{ and } 1.5 \times 10^8)$ CFU/ml) were prepared using а spectrophotometer and poured into sterile tubes. After adding 20% glycerol to the tubes, they were kept at -20° C until use (Barbour & Priest, 1986).

#### **Feed preparation**

The probiotic diet was prepared daily by supplementing 2 ml of the suspension of *L. casei*  $(1.5 \times 10^4, 1.5 \times 10^7, \text{ and } 1.5 \times 10^8 \text{ CFU/ml})$ with commercial feed (BioMar, France) and Incubate in ice for 15 minutes to absorb bacteria. The diet of the control group was prepared by combining the commercial feed with an equivalent volume of PBS (i.e., 2 ml). The diets were given based on 2% of fish body weight twice daily at 9 AM and 16 PM (Wang *et al.* 2016).

#### **Experimental trials**

After the adaptation period, the fish were randomly divided into four groups with two replications (20 fish per aquarium) and then fed with different diets for 25 days. The groups included P1 (feeding with the probiotic diet at the concentration of  $1.5 \times 10^4$  CFU/ml), P2 (feeding with the probiotic diet at the concentration of  $1.5 \times 10^7$  CFU/ml), P3 (feeding with the probiotic diet at the concentration of  $1.5 \times 10^8$  CFU/ml), and C as the control group which was fed by the basic diet.

At the beginning and end of the experiment, five fish were randomly caught from each aquarium to ascertain the weight (WG) and total length (TL) of the fish using a scale with the accuracy of 0.01 g and a standard ruler with the accuracy of 1 mm, respectively. Also, the effects of different concentrations of the probiotics on intestinal morphology were assessed at the end of the study period by randomly catching two fish from each group and Euthanized using clove powder according to the method of Wong et al. (2014). Then, an incision was made along the abdominal line, and the fish were placed in a tube containing 10% formalin (in a quantity of five times of the sample mass). To complete the fixation process, formalin was replaced after 24 hours. The histological slides were prepared by placing the fixed intestine specimens in alcohol solutions with ascending concentrations for dehydration and in xylene for clarification. Then the specimens were immersed into melted paraffin to penetrate into the tissue. Tissue sections (5-micron diameter) were prepared using a microtome device and then placed on a slide. Finally, hematoxylin-eosin (H&E) staining was performed, and histological examinations were conducted under an optical microscope (Olympus BX51; Olympus, Tokyo, Japan) (Pirarat et al., 2011). Measurement of Villi was done using Image-j application.

#### Statistical analysis

After checking the normality of data distribution using the Kolmogorov-Smirnov test, statistical analyses was performed in SPSS software version 18 using one-way analysis of variance (ANOVA). Finally, the results were reported as mean  $\pm$  standard deviation (Mean  $\pm$  SEM), and p < 0.05 was considered as the statistical significance level.

# Results

## Growth performance

The results of growth performance have been summarized in Table 1, according to which growth indices on day 0 were the same in all the groups, and on day 25th, no significant differences were observed between the groups. Regarding weight gain at the end of the experiment, the highest increase was observed in the P3 group; however, no significant differences were noticed between the groups (P = 0.07). The highest increase in TL was related to the P3 group, but again, no significant difference was reported between the groups (P=0.17). Regarding the condition factor, the largest decrease was observed in the P3 group; however, the differences between the groups were statistically insignificant (P =0.31).

**Table 1.** Growth performance in zebrafish fed with different concentrations of probiotics on the first and  $25^{\text{th}}$  days of the onset of feeding (data are expressed as mean  $\pm$  SD)

	Day 0				Day 25			
	P1	P2	P3	С	P1	P2	P3	С
W	0.27±0.2	0.25±0.03	0.28±0.02	$0.24{\pm}0.02$	0.33±0.02	0.31±0.01	0.35±0.01	0.26±0.04
TL	$2.88 \pm 0.1$	$2.74{\pm}0.2$	2.92±0.1	$2.88 \pm 0.1$	3.32±0.1	3.16±0.1	3.44±0.1	3.04±0.1
CF	1.12±0.1	1.22±0.1	$1.10{\pm}0.07$	0.98±0.1	$0.86 \pm 0.06$	$0.96 \pm 0.05$	$0.84{\pm}0.05$	$0.84 \pm 0.02$

#### Intestinal morphology

As shown in Table 2, in the experimental groups (P1, P2, P3, and C), intestinal villous

appeared normal without any tissue damage in all regions. However, the length of intestinal

63

villous in the probiotic groups showed a significant increase compared to the control group (p < 0.05). Although in the P3 group, intestinal villous were longer compared to other groups, there was no significant difference in the length of villous between the

groups fed with different concentrations of the probiotics (i.e., P1, P2, P3) (p>0.05). Moreover, the number of goblet cells was increased in probiotic groups when compared to the control group but this difference was not statistically significant (p>0.05, Fig. 1).

Table 2. The effects of feeding with Lacticaseibacillus casei probiotic on the length of intestinal villous in zebrafish

Treatment	P1	P2	P3	С				
Villous length	$76.6 \pm 1.5^{a}$	$78.6 \pm 2.5^{a}$	$79.3\pm4.7^{\mathrm{a}}$	$63.3 \pm 1.5^{b}$				
Determinente d'an many l'atendand deviation Different avail letters about simificant differences hatenen tractment anome								

Data presented as mean ± standard deviation. Different small letters show significant differences between treatment groups

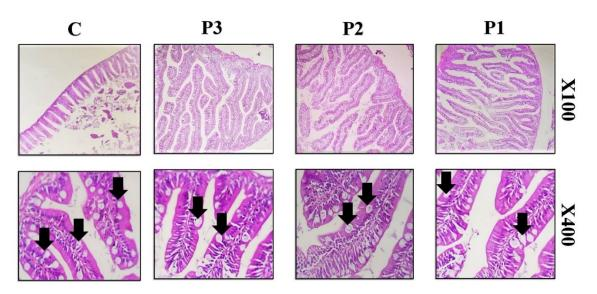

**Figure 1.** Histological structure of intestine of zebrafish. P1: feeding with the probiotic diet at the concentration of  $1.5 \times 10^4$  CFU/ml. P2: feeding with the probiotic diet at the concentration of  $1.5 \times 10^7$  CFU/ml. P3: feeding with the probiotic diet at the concentration of  $1.5 \times 10^8$  CFU/ml. C: control group. Thick arrows indicate goblet cells (H&E staining).

## Discussion

Probiotics have several effects on the biological functions of aquatic animals, among which the most prominent positive effects of dietary probiotics are observable on the growth rate of these animals (Carnevali et al., 2017). According to the results of the present study, feeding with different concentrations of probiotics exerted positive effects on the body weight and the total body length of the fish; however, changes in these growth parameters were not statistically significant. In this regard, several studies have proven the effects of probiotics on improving fish growth indices, such as Dawood *et al.* (2016), Avella *et al.* (2012), and González-Félix *et al.* (2018). According to the results of the present study, feeding with *L. casei* probiotic at the concentrations of  $1.5 \times 10^8$  and  $1.5 \times 10^7$  CFU/ml had the greatest and lowest effects on the growth rate of the fish, respectively. Nevertheless, we found that these results were statistically insignificant. For explanation, and according to a study by Vand *et al.* (2014) investigating the effects of feeding with different concentrations of *L. casei* probiotic (i.e.,  $10^6$ ,  $10^7$ , and  $10^8$ ) for 60 days on the growth parameters of *Barbus grypus* fish, one can note that a relative short duration of feeding with the probiotics in our study.

In general, feeding with probiotics leads to more effective absorption of nutrients and thus increases the growth of aquatic animals (Zang et al., 2019). The possible mechanisms involved in this phenomenon can be the role of probiotics in detoxifying nutrients, the breakdown of indigestible dietary compounds by hydrolyzing enzymes such as amylase and protease, and the production of vitamins such as biotin and vitamin B12, promoting the growth and development of hosts (Suzer et al., 2008; Balcázar et. al., 2006). Also, Qin et al. (2018) and Avella et al. (2012) studied the mechanisms through which probiotics would affect the growth of fish. Qin et al. (2018) (2018) used L. casei; Avella et al. (2012) applied L. rhamnosus, and both studies revealed that feeding with the probiotics increased the levels of insulin-like growth factor (IGF-1) and IGF-2 in zebrafish. So, this could also be a possible mechanism through which L. casei improved zebrafish growth parameters in the present study. Future studies are recommended to focus on the cellular pathways involved in the positive effects of these probiotics, which will also be investigated by the present research team.

Regarding intestinal morphological analyses in the present study, we observed an

increase in the number of goblet cells and increased intestinal villous length in the groups fed with *L. casei* probiotic. This highlights one of the positive effects of probiotics on the structure and function of the gastrointestinal tract in fish. In this regard, several studies have shown that probiotics improved intestinal structure in terms of the homogeneity, density, and/or length of intestinal villous (Sáenz de Rodrigáñez *et al.* 2009; Standen *et al.* 2016).

Similar to the results of the present study, feeding with lactobacilli was reported to have positive impacts on intestinal morphology in zebrafish in studies by Qin et al. (2018) and Falcinelli et al. (2015). Lactobacillus rhamnosus and L. lactis, as lactic acid bacteria, have previously been shown to increase intestinal villous length and improve the microscopic morphology of the intestine in tilapia fish (Xia et al., 2018). In addition, in the study of Pirarat et al. (2011), a significant increase in the length of intestinal villous was observed in the tilapia fish fed with probiotic supplements as compared to the group receiving the basic diet. This was in accordance with the results of our study in zebrafish.

Other studies investigating the effects of feeding with probiotics on increasing the length of intestinal villous in fish are González-Félix *et al.* (2018) in a study on *Totoaba macdonaldi* and Merrifield *et al.* (2010) in their study on the effects of *Pediococcus acidilactici* on the proximal part of the intestine of rainbow trout. On the other hand, in contrast to our results, Jang *et al.* 

(2019) stated that feeding Olive flounder (Paralichthys olivaceus) with probiotics did not have a significant effect on the length of intestinal villous compared to the control group, the possible mechanisms that may be involved in increasing the length of intestinal villous, as observed in the present study, includes the production of short-chain fatty acids from sugars in the gastrointestinal tract by the act of probiotic bacteria. This is important as short-chain fatty acids, especially butyric acid, are the principal energy sources of intestinal epithelial cells, so this activity, as mentioned by Pelicano et al. (2005), can play an important role in increasing the length of intestinal villous.

Other histological changes in intestinal tissue sections was increase the number of intestinal goblet cells. Several reports, including Reda and Selim (2015) and Standen et al. (2016) have reported an elevation in the number of goblet cells after feeding with probiotics. In this regard, according to Lazado and Caipang (2014), increase goblet cell count can subsequently lead to increase mucus production, therefore hindering pathogens from binding to receptors on intestinal epithelium.

Overall, preserving and strengthening the intestinal bacterial flora can maintain and enhance the structure and function of intestinal epithelium in fish partly by inhibiting the attachment of potential pathogens, and thus repressing the production of their virulence factors such as extracellular enzymes and toxins. As a result, mucosal damage is reduced, and the disruption of the intestinal epithelium integrity is prevented (Ringø *et al.*, 2010). Another noteworthy point is that the increased length of intestinal villous, as observed in this study, can increase the absorption of nutrients from the intestine, as expressed by Standen *et al.* (2016) and Pirarat *et al.* (2011). Considering the remarkable increase in intestinal villous length, which was observed in the present study, extending the duration of feeding with probiotics would have significantly improved the growth parameters compared to the control group. In this regard, due to the importance of the growth rate of fish in the aquaculture industry, the probiotic of *L. casei* can be used as a dietary supplement to achieve this goal.

# **Conflict of interest**

Authors have no conflict of interest on this work.

# References

Aryana, K.J. and Olson, D.W., 2017. A 100-Year Review: Yogurt and other cultured dairy products. *Journal of Dairy Science*, *100*(12), 9987-10013.

Avella, M.A., Place, A., Du, S.j., Williams, E., Silvi, S., Zohar, Y., Carnevali, O., 2012. Lactobacillus rhamnosus accelerates Zebrafish backbone calcification and gonadal differentiation through effects on the GnRH and IGF systems. PLoS One. 7(9), e45572.

Balcázar, J.L., De Blas, I., Ruiz-Zarzuela, I., Cunningham, D., Vendrell, D. and Múzquiz, J.L., 2006. The role of probiotics in

aquaculture. *Veterinary* microbiology, 114(3-4), 173-186.

Barbour, E.A. and Priest, F.G., 1986. The preservation of lactobacilli: a comparison of three methods. *Letters in Applied Microbiology*, *2*(4), 69-71.

Bhavani, A.L. and Sundar, S.K., 2014. Optimization of various parameters for enhancement of dextransucrase production by Lactic acid bacteria of the cocci group. *International Journal of Current Microbiology and Applied Sciences, 3*, 849-857.

Carnevali, O., Maradonna, F. and Gioacchini, G., 2017. Integrated control of fish metabolism, wellbeing and reproduction: the role of probiotic. *Aquaculture*, *472*, 144-155.

Dawood, M.A., Koshio, S., Ishikawa, M., Yokoyama, S., El Basuini, M.F., Hossain, M.S., Nhu, T.H., Dossou, S. and Moss, A.S., 2016. Effects of dietary supplementation of *Lactobacillus rhamnosus* or/and *Lactococcus lactis* on the growth, gut microbiota and immune responses of red sea bream, Pagrus major. *Fish & Shellfish Immunology*, 49, 275-285.

EFSA Panel on Biological Hazards (BIOHAZ), 2017. Update of the list of QPS-recommended biological agents intentionally added to food or feed as notified to EFSA 5: suitability of taxonomic units notified to EFSA until September 2016. *EFSA Journal*, *15*(3), e04663.

Falcinelli, S., Picchietti, S., Rodiles, A., Cossignani, L., Merrifield, D.L., Taddei, A.R., Maradonna, F., Olivotto, I., Gioacchini, G. and Carnevali, O., 2015. *Lactobacillus rhamnosus* lowers Zebrafish lipid content by changing gut microbiota and host transcription of genes involved in lipid metabolism. *Scientific reports*, *5*(1), 1-11.

González-Félix, M.L., Gatlin III, D.M., Urquidez-Bejarano, P., de la Reé-Rodríguez, C., Duarte-Rodríguez, L., Sánchez, F., Casas-Reyes, A., Yamamoto, F.Y., Ochoa-Leyva, A. and Perez-Velazquez, M., 2018. Effects of commercial dietary prebiotic and probiotic supplements on growth, innate immune responses, and intestinal microbiota and histology of *Totoaba macdonaldi. Aquaculture, 491*, 239-251.

Jang, W.J., Lee, J.M., Hasan, M.T., Lee, B.J., Lim, S.G. and Kong, I.S., 2019. Effects of probiotic supplementation of a plant-based protein diet on intestinal microbial diversity, digestive enzyme activity, intestinal structure, and immunity in olive flounder (*Paralichthys olivaceus*). *Fish & shellfish immunology*, 92, 719-727.

Keller, J.M. and Keller, E.T., 2018. The use of mature Zebrafish (*Danio rerio*) as a model for human aging and disease. *Conn's handbook of models for human aging*, 351-359.

Kuebutornye, F.K., Lu, Y., Abarike, E.D., Wang, Z., Li, Y. and Sakyi, M.E., 2020. In vitro assessment of the probiotic characteristics of three bacillus species from

the gut of nile tilapia, *oreochromis niloticus*. *Probiotics* and *antimicrobial proteins*, *12*(2), 412-424.

Lazado, C.C., Caipang, C.M.A., Brinchmann, M.F. and Kiron, V., 2011. In vitro adherence of two candidate probiotics from Atlantic cod and their interference with the adhesion of two pathogenic bacteria. *Veterinary microbiology*, *148*(2-4), 252-259.

Lazado, C.C. and Caipang, C.M.A., 2014. Mucosal immunity and probiotics in fish. *Fish* & *shellfish immunology*, *39*(1), 78-89.

Merrifield, D.L., Harper, G.M., Dimitroglou, A., Ringø, E. and Davies, S.J., 2010. Possible influence of probiotic adhesion to intestinal mucosa on the activity and morphology of rainbow trout (*Oncorhynchus mykiss*) enterocytes. *Aquaculture Research*, 41(8), 1268-1272.

Mirabdollah Elahi, S.S.M., Mirnejad, R., Kazempoor, R. and Sotoodehnejadnematalahi, F., 2020. Study of the Histopathologic Effects of Probiotic *Lactobacillus acidophilus* in Exposure to *E. coli* O157: H7 in Zebrafish Intestine. *Iranian Red Crescent Medical Journal*, 22(4), p.6.

Najafabad, M.K., Imanpoor, M.R., Taghizadeh, V. and Alishahi, A., 2016. Effect of dietary chitosan on growth performance, hematological parameters, intestinal histology and stress resistance of Caspian kutum (*Rutilus frisii kutum* Kamenskii, 1901) fingerlings. *Fish* physiology and biochemistry, 42(4), 1063-1071.

Nguyen, T.L., Park, C.I. and Kim, D.H., 2017. Improved growth rate and disease resistance in olive flounder, *Paralichthys olivaceus*, by probiotic *Lactococcus lactis* WFLU12 isolated from wild marine fish. *Aquaculture*, 471, 113-120.

Pelicano, E.R.L., Souza, P.A., Souza, H.B.A., Figueiredo, D.F., Boiago, M.M., Carvalho, S.R. and Bordon, V.F., 2005. Intestinal mucosa development in broiler chickens fed natural growth promoters. *Brazilian Journal of Poultry Science*, 7, 221-229.

Peredo, A.M., Buentello, A., Gatlin III, D.M. and Hume, M.E., 2015. Evaluation of a dairy-yeast prebiotic in the diet of juvenile Nile Tilapia, *Oreochromis niloticus*. *Journal of the World Aquaculture Society*, 46(1), 92-101.

Pirarat, N., Pinpimai, K., Endo, M., Katagiri, T., Ponpornpisit, A., Chansue, N. and Maita, M., 2011. Modulation of intestinal morphology and immunity in nile tilapia (*Oreochromis niloticus*) by *Lactobacillus rhamnosus* GG. *Research in veterinary science*, 91(3), e92-e97.

Qin, C., Xie, Y., Wang, Y., Li, S., Ran, C., He, S. and Zhou, Z., 2018. Impact of *Lactobacillus casei* BL23 on the host transcriptome, growth and disease resistance in larval Zebrafish. *Frontiers in physiology*, *9*, 1245.

68

Reda, R.M. and Selim, K.M., 2015. Evaluation of Bacillus amyloliquefaciens on the growth performance, intestinal morphology, hematology and body composition of Nile tilapia, *Oreochromis niloticus*. *Aquaculture International*, *23*(1), 203-217.

Ringø, E., Løvmo, L., Kristiansen, M., Bakken, Y., Salinas, I., Myklebust, R., Olsen, R.E. and Mayhew, T.M., 2010. Lactic acid bacteria vs. pathogens in the gastrointestinal tract of fish: a review. *Aquaculture Research*, *41*(4), 451-467.

Sáenz de Rodrigáñez, M.A., Díaz-Rosales, P., Chabrillón, M., Smidt, H., Arijo, S., León-Rubio, J.M., Alarcón, F.J., Balebona, M.C., Moriñigo, M.A., Cara, J.B. and Moyano, F.J., 2009. Effect of dietary administration of probiotics on growth and intestine functionality of juvenile Senegalese sole (*Solea senegalensis*, Kaup 1858). *Aquaculture Nutrition*, *15*(2), 177-185.

Standen, B.T., Peggs, D.L., Rawling, M.D., Foey, A., Davies, S.J., Santos, G.A. and Merrifield, D.L., 2016. Dietary administration of a commercial mixed-species probiotic improves growth performance and modulates the intestinal immunity of tilapia, Oreochromis niloticus. *Fish & Shellfish Immunology*, 49, 427-435.

Suzer, C., Çoban, D., Kamaci, H.O., Saka, Ş., Firat, K., Otgucuoğlu, Ö. and Küçüksari, H., 2008. Lactobacillus spp. bacteria as probiotics in gilthead sea bream (*Sparus aurata*, L.) larvae: effects on growth performance and digestive enzyme activities. *Aquaculture*, *280*(1-4), 140-145.

Vand, Z.D.A., Alishahi, M. and Tabande, M.R., 2014. Effects of different levels of *Lactobacillus casei* as probiotic on growth performance and digestive enzymes activity of Barbus.

Wang, Y., Ren, Z., Fu, L. and Su, X., 2016. Two highly adhesive lactic acid bacteria strains are protective in Zebrafish infected with *Aeromonas hydrophila* by evocation of gut mucosal immunity. *Journal of applied microbiology*, *120*(2), 441-451.

Wong, D., von Keyserlingk, M.A., Richards, J.G. and Weary, D.M., 2014. Conditioned place avoidance of Zebrafish (*Danio rerio*) to three chemicals used for euthanasia and anaesthesia. *PLoS One*, *9*(2), p.e88030.

Xia, Y., Lu, M., Chen, G., Cao, J., Gao, F., Wang, M., Liu, Z., Zhang, D., Zhu, H. and Yi, M., 2018. Effects of dietary *Lactobacillus rhamnosus* JCM1136 and *Lactococcus lactis* subsp. lactis JCM5805 on the growth, intestinal microbiota, morphology, immune response and disease resistance of juvenile Nile tilapia, *Oreochromis niloticus*. *Fish & shellfish immunology*, *76*, 368-379.

Xu, C., Yan, S., Guo, Y., Qiao, L., Ma, L., Dou, X. and Zhang, B., 2020. Lactobacillus casei ATCC 393 alleviates Enterotoxigenic *Escherichia coli* K88-induced intestinal barrier dysfunction via TLRs/mast cells pathway. *Life sciences*, 244, 117281. Yang, G., Cao, H., Jiang, W., Hu, B., Jian, S., Wen, C., Kajbaf, K., Kumar, V., Tao, Z. and Peng, M., 2019. Dietary supplementation of *Bacillus cereus* as probiotics in Pengze crucian carp (*Carassius auratus* var. Pengze): Effects on growth performance, fillet quality, serum biochemical parameters and intestinal histology. *Aquaculture Research*, 50(8), 2207-2217.

Zang, L., Ma, Y., Huang, W., Ling, Y., Sun, L., Wang, X., Zeng, A., Dahlgren, R.A., Wang, C. and Wang, H., 2019. Dietary *Lactobacillus plantarum* ST-III alleviates the toxic effects of triclosan on Zebrafish (*Danio rerio*) via gut microbiota modulation. *Fish & shellfish immunology*, *84*, 1157-1169.